

Case Report

Neck Fusocellular Fibrosarcoma - A rare presentation of a rare disease

Marta Reia^{1*}, Carlos Quintana² and Carlos Penalva Santos³¹Department of General Surgery, Santa Luzia Hospital, Elvas, Portugal, Extremadura University, Spain²Department of Anatomical Pathology, Espírito Santo Hospital, Portugal³Department of General Surgery, Santa Luzia Hospital, Portugal***Corresponding author**

Marta Reia, Department of General Surgery, Santa Luzia Hospital, Portugal, Tel: 00351910142993; Email: marta.o.reia@gmail.com

Submitted: 29 April, 2020**Accepted:** 30 May, 2020**Published:** 02 June, 2020**Copyright** © 2020 Reia M, et al.**ISSN:** 2373-9819**OPEN ACCESS****Keywords**

• Neck soft tissue, Fibrosarcoma, Fusocellular fibrosarcoma, Fusocellular mesenchymous sarcoma

Abstract

Sarcomas are an uncommon diversified group of neoplasms, which affects soft tissue: muscle, fatty tissue, lymphatics, blood vessels and nerves.

Soft tissue sarcomas (STS) account for approximately 1% of all adults' malignancies. They are hard to diagnose, requiring image exams, and immunohistochemical and molecular tests to confirm the diagnosis. The treatment is multidisciplinary, involving surgery, radiotherapy, chemotherapy, and monoclonal therapy, depending on the

Presenting stage of the disease.

This article reports a clinical case of a fusocellular fibrosarcoma in a 20-year-old female, presenting with a cervical indolent mass. The histologic exam revealed an incomplete excision of the lesion (R1) and it showed aspects related to a undifferentiated fusocellular fibrosarcoma, (G3).

This case was discussed in multidisciplinary consultation and the patient was referred to a Sarcoma Group in a tertiary center, where a new surgery was performed for excision of the remaining disease. The anatomic-pathologic review showed a complete excision (R0), but with an insufficient margin, so that the patient was reoperated to obtain larger margins. The pathological exam of this new sample was negative for atypia. After surgical treatment, it was decided by the multidisciplinary team adjuvant treatment with radiotherapy. Follow-up: without evidence of disease relapse until today, eight years after diagnosis.

This case is relevant regarding the rarity of this tumors and the importance of obtaining sufficient margin to avoid relapse. We may remain unnoticed because of its indolent presentation, which can delay the diagnosis, several times presenting with advanced disease, reducing therapeutic options and survival.

ABBREVIATIONS

STS: Soft tissue sarcomas; MRI: Magnetic Resonance Imaging; CTscan: Computerized Tomography Scan; WHO: World Health Organization, FNCLCC: French Fédération Nationale des Centre de Lutte Contre le Cancer, NCI: National Cancer Institute, UICC: Union for International Cancer Control, AJCC: American Joint Committee on Cancer

INTRODUCTION

Sarcomas are uncommon diversified group of neoplasms, which affects soft tissue: muscle, fatty tissue, lymphatics, blood vessels and nerves. The anatomic distribution include the extremities (43%), the trunk (10%), visceral (19%), retroperitoneum (15%) or head and neck (9%) [1].

Soft tissue sarcomas (STS) account for approximately 1% of all adults malignancies [1-3].

The true incidence of sarcomas is underestimated, in Europe being estimated in 4,5/1000 per year [4].

The main factor risks are hereditary syndromes like retinoblastom, neurofibromatosis type I, tuberous sclerosis,

familial adenomatous poliposis, Gardner syndrome, LiFraumenni syndrome, Wegener syndrome and Gorlin Syndrome. Previous radiotherapy treatments are also an important risk factor.

The majority of sarcomas are clinically asymptomatic, but they can present as rapidly growing lesions, compressing nearby organs or spread in the form of secondary lesions.

STS have hematogenous spreading pattern and most commonly metastasizes to the lungs [1].

Soft tissue sarcomas are hard to diagnose, requiring image exams, and immunohistochemical and molecular tests to confirm the diagnosis. The treatment is multidisciplinary, involving surgery, radiotherapy, chemotherapy, and monoclonal therapy, depending on the stage of the disease.

CASE PRESENTATION

This case report: 20-year-old female patient, without previous medical or familiar history, whom was referred to consultation with a painless mass in the posterior cervical region. In the physical exam, this was an indurated mass, but not of petrous

consistency, painless at palpation, but adherent to the superficial and deep surrounding tissue. No

inflammatory sings were present, neither it was haemorrhagic.

As part of complementary study, the patient did an ultrasound which revealed an ovalated lesion, with 61mm in diameter, regular border, hypoecogenic, heterogeneous and with central vascularization.

Regarding the apparent benign sings described, the patient underwent surgical excision of this lesion, without complications.

The histologic exam revealed an incomplete excision of the lesion (R1) and it showed aspects related to a undifferentiated fusocellular fibrossarcoma, (G3). The detailed report revealed an infiltrative mesenquimatus pattern of proliferation, fusocellular, hypercelular and fasciculated, with moderate nuclear polymorphism; scattered

proeminent nucleols, and fibro-hyalin stroma. There were necrotic areas, and a mitotic index of 30 figures / 10 hpf. (Figures 1-4)

The imuno-hystochemical study was positive for markers BCL-2, CD-99 and vimentin; it showed a Ki-67 of 25%. It was negative for markers pancytokeratin AE1/AE3, cytokeratina 7, cytokeratina 20, CAM5.2, S100, CD45, CD20, CD34, CD31, CD117, CD57 CD68, actin, desmin, myoglobin, EMA, FXIII and collagen IV. (Figures 3 and 4).

This case was then discussed in multidisciplinary consultation in the Hospital of Santa Luzia, Elvas, and it was decided to refer to a terciary center - Sarcoma Group Consultation, at the Portuguese Institute of Oncology, in Coimbra - for further treatment.

The patient underwent oncologic staging with cervical magnetic resonance (MRI) and thoraco-abdomino-pelvic CT scan. The cervical MRI showed subcitracial residual lesion, 15x7mm, no signs of lymphatic invasion, nor other lesions; and the CT scan also excluded secondary disease.

After multidisciplinary evaluation, the decision was to perform new surgery for excision of the remaining disease.

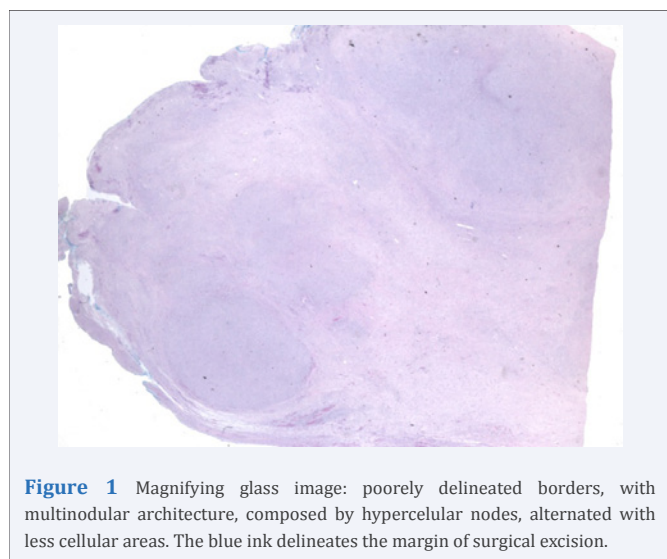

Figure 1 Magnifying glass image: poorly delineated borders, with multinodular architecture, composed by hypercellular nodes, alternated with less cellular areas. The blue ink delineates the margin of surgical excision.

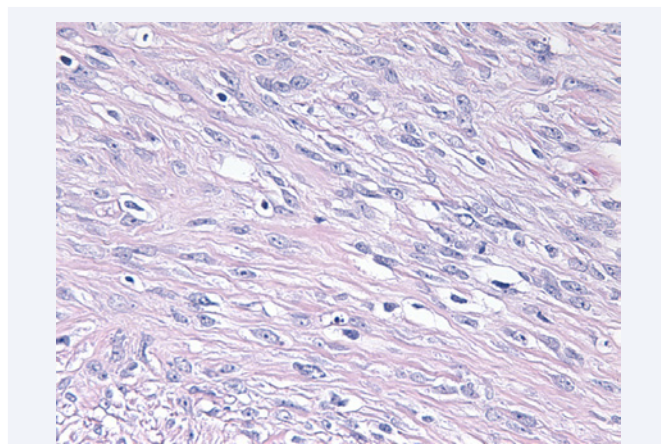

Figure 2 Microscope image: Neoplastic cells with light and eosinophilic cytoplasm, with poorly defined borders, elongated and vesicular nucleolus, with fine chromatin and visible nucleolus.

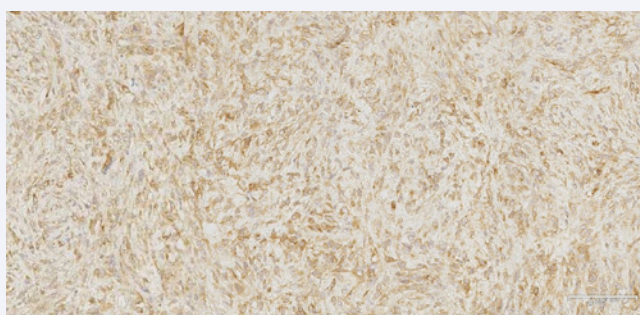

Figure 3 Positive imuno-hystochemical analysis for marker BCL-2.

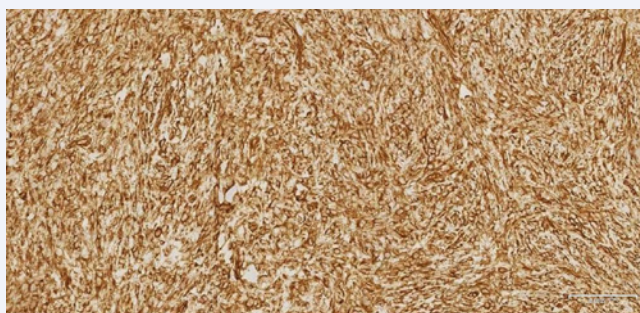

Figure 4 Positive imuno-hystochemical analysis for marker Vimentin.

The anatomo-pathologic review showed a complete excision, but with an insufficient margin, and the patient was reoperated to obtain larger margins, which went without complications.

The pathological exam of this new sample was negative for atypia.

After this surgical treatment, it was decided by the multidisciplinary team adjuvante treatment with radiotherapy.

Until the present date, eight years after surgery, the patient remains us follow-up at the Sarcoma Group Consultation, with no further incidents.

DISCUSSION

Soft tissue chapter is one of the most complex and demanding of Pathological Anatomy, with multiple entities with distinct biologic behaviour. In 2013, the World Health Organization (WHO) established a new soft tissue tumors classification, stressing the detailed clinical, histological and genetic features of this tumors, made possible by the

most recent information's provided by cytogenetic and molecular. Additionally, this classification includes a revised categorization of biological behavior, which allows for two distinct types of intermediate malignancy [2].

Benign mesenchymal tumours outnumber sarcomas by at least 100. Soft tissue sarcomas become more frequent with increasing age, and about 10% of the patients present with detectable metastasis at the time of diagnosis, usually in the lungs [2].

The etiology is unknown, but multiple causes are referred, including genetic and environmental factors, irradiation, viral infections (HPV8, EBV) and immune deficiency.

Irrespectively of this causes, the majority of soft tissue sarcomas seem to arise *de novo*, without an apparent causative factor [2]

Clinically, these lesions commonly present as painless, accidentally detected tumors, without functional defects or repercussion in general health, despite the often large tumour volume.

These lesions are better characterized by magnetic resonance imaging (MRI), which has the ability to distinguish tumour tissue from adjacent muscle and fat, besides the information regarding the lesion size, relationship to muscle compartments, fascial planes, and bone and neurovascular structures. It also provides data about the intrinsic characteristics of the tumour (hemorrhage, necrosis, edema, cystic and myxoid degeneration, and fibrosis).

The CT scan is performed at the time of the diagnosis, searching for the evidence of lung metastasis. PET is also a valuable exam, giving information regarding the biological activity of soft tissue masses.

The histologic characterization of these masses is of paramount importance, for the accurate diagnosis, tailored treatment, and prognostic implications. This is better obtained with a core biopsy, and fine needle aspiration is not usually performed, given its limited sampling.

The pathologic assessment of these samples is often difficult, so that several techniques have been used as an adjuvant to morphologic diagnosis (IHC, cytogenetics, molecular genetics).

The new WHO classification redefines the biological potential of these tumours, classifying them as benign, intermediate (locally aggressive), intermediate (rarely malignant), and malignant.

Additionally, the histological grading of soft tissue tumours is obtained for its prognostic implications. The FNCLCC (French Fédération Nationale des Centre de Lutte Contre le Cancer) and NCI (United States National Cancer Institute) grading systems are

the two most widely used systems for this purpose, providing a score and grade after evaluation of the tumour differentiation, mitotic rate and amount of tumour necrosis [1,2]

With all this information, the disease may be staged. The major staging system used is the one developed by the Union for International Cancer Control (UICC) and the American Joint Committee on Cancer (AJCC), clinically useful and of prognostic value, using the TNM system [1,2].

Surgery remains the standard treatment of soft tissue tumours, but radiotherapy and chemotherapy are also often indicated, especially in bulkier and high-grade lesions. This approach is defined by an expert multidisciplinary team. A properly executed surgical resection is the most importante part of the overall treatment, with clear margins from

tumour (preferentially >1cm), dictated by the size, anatomical location, relation with normal structures, and functional implications. The need for reconstructive surgical procedures may be considered. The margin status is the most important prognostic factor.

In areas where severe loss of function is likely, or the lesion is adjacent to major neurovascular bundles, the role of adjuvant or neoadjuvant radiotherapy and/or chemotherapy becomes more relevant, to downstage larger lesions and reduce the probability of local failure. More recently, targeted therapy has also shown promising results in patients with certain histologic types of advanced or metastatic soft tissue tumours [1].

Fibrossarcoma represent about 10% of musculoskeletal sarcomas, diagnosed more commonly in patients in the fourth decade. It may present as a soft tissue mass or as a bone tumour. When it affects soft tissue, the age spectrum is wider [5].

As many other sarcomas, soft tissue fibrossarcoma often present as a painless mass, frequently arising deep to the muscular fascia, and may become extremely large until the diagnose is obtained [5].

Fibrossarcoma originates from mesenchymal cells, which transforms in tumors of malignant fibroblasts and collagen. Well-differentiated forms have multiple plump fibroblastos with deeply staining nuclei in a rich collagen background, but high grade lesions are very cellular, with marked cellular atypia and mitotic activity, with sparse Matrix [4]

The fusocellular variant is an uncommon variant within fibrossarcomas, with fish-bonelike cell fascicles. This kind of cell morphology is detected in many other sarcomas (malignant fibrous histiocytoma, leiomyosarcoma, monohasic fase of synovial sarcoma, neurogenic sarcoma), and differential diagnosis is not always easy [6].

The treatment strategy is the the same as stated previously, requiring optimal biopsy and surgery, with appropriate margins. In soft tissue lesions, radiation therapy is often employed as adjuvant treatement, while chemotherapy is used in higher grade lesions [5].

In this case report, the definitive diagnostic was a soft tissue fusocellular fibrossarcoma, stage IA: T1 N0 M0 G3 [FNCLCC score 7: Tumor undifferentiation 3 (high-grade), Mitotic count

3 (regarding >20 mitosis per 10hpf), Tumor necrosis 1 (<50% tumor necrosis)].

The initial approach has been the excision of a primitive lesion of the skin, which revealed the fibrossarcoma, followed by completion of resection requiring additional margin enlargement and adjuvant radiotherapy, with no signs of relapse until today.

ACKNOWLEDGEMENTS

We would like to show our gratitude to Dr. Carlos Quintana (Head of Department) from Anatomical Pathology Department of the Espírito Santo Hospital in Évora, Portugal, for providing the images of the histopathologic analysis of this case's specimen.

REFERENCES

1. National Comprehensive Cancer Center (NCCN) Guidelines, Clinical Practice Guidelines in Oncology, Soft Tissue Sarcoma; Version 6. 2019; February 10, 2020.
2. World Health Organization (WHO) classification of soft tissue tumours. 2013.
3. Ryan, C, Meyer J. Clinical presentation, histopathology, diagnostic evaluation, and staging of soft tissue sarcoma; Up To Date; 2020.
4. Casali P, Abecassis N, Bauer S, Biagini R, Bielack S, Bonvalot S, et al. Soft tissue and visceral sarcomas: ESMO–EURACAN Clinical Practice Guidelines for diagnosis, treatment and follow-up; Ann Oncol. 2018; 29 (Supplement 4): iv51-iv67.
5. Dickey I. Fibrosarcoma. E-medicine, Medscape. 2018.
6. Ramón Y, Cajal S. Tumores de células fusiformes. Servicio de Anatomía Patológica del Hospital Universitario Vall d'Hebron, Barcelona and Sociedad Española de Anatomía Patológica; Spain.

Cite this article

Reia M, Quintana C, Santos CP (2020) Neck Fusocellular Fibrosarcoma - a rare presentation of a rare disease. JSM Clin Case Rep 8(1): 1174.